

University of Kentucky

UKnowledge

Pediatrics Faculty Publications

Pediatrics

3-6-2014

Syphilis: A Forgotten Sexually Transmitted Disease?

Amy Burnett

University of Kentucky, amy.burnett1@uky.edu

Hatim A. Omar

University of Kentucky, hatim.omar@uky.edu

Follow this and additional works at: https://uknowledge.uky.edu/pediatrics_facpub



Part of the [Diseases Commons](#), [Gender and Sexuality Commons](#), and the [Pediatrics Commons](#)

[Right click to open a feedback form in a new tab to let us know how this document benefits you.](#)

Repository Citation

Burnett, Amy and Omar, Hatim A., "Syphilis: A Forgotten Sexually Transmitted Disease?" (2014). *Pediatrics Faculty Publications*. 46.

https://uknowledge.uky.edu/pediatrics_facpub/46

This Article is brought to you for free and open access by the Pediatrics at UKnowledge. It has been accepted for inclusion in Pediatrics Faculty Publications by an authorized administrator of UKnowledge. For more information, please contact UKnowledge@lsv.uky.edu.

Syphilis: A Forgotten Sexually Transmitted Disease?

Digital Object Identifier (DOI)

<https://doi.org/10.3389/fpubh.2014.00015>

Notes/Citation Information

Published in *Frontiers in Public Health*, v. 2, article 15, p. 1.

© 2014 Burnett and Omar.

This is an open-access article distributed under the terms of the [Creative Commons Attribution License \(CC BY\)](#). The use, distribution or reproduction in other forums is permitted, provided the original author(s) or licensor are credited and that the original publication in this journal is cited, in accordance with accepted academic practice. No use, distribution or reproduction is permitted which does not comply with these terms.

Reprinted as a book chapter in *Child and Adolescent Health Yearbook 2015*. Joav Merrick, (Ed.). p. 97-100.

Reprinted as a book chapter in *Sexuality: Some International Aspects*. Joav Merrick, & Donald E. Greydanus, (Eds.). p. 69-71.

Reprinted as an article in *International Journal of Child and Adolescent Health*, v. 8, no. 1, p. 87-88.



Syphilis: a forgotten sexually transmitted disease?

Amy Burnett and Hatim A. Omar*

Division of Adolescent Medicine, Kentucky Children's Hospital, University of Kentucky College of Medicine, Lexington, KY, USA

*Correspondence: haomar2@uky.edu

Edited and reviewed by:

Joav Merrick, Ministry of Social Affairs, Israel

Keywords: syphilis, STD, adolescent sexuality, secondary syphilis

INTRODUCTION

Syphilis has declined significantly over the last 30 years. Due to that success, many physicians no longer have the skills to recognize its symptoms (1). We present a case of syphilis as a demonstration of this fact and hope that health professionals in the field of adolescent medicine will think about this diagnosis in their clinical work.

CASE REPORT

A 17-year-old African-American male presented to the adolescent medicine clinic with the complaint of bilateral inguinal swelling for 3 weeks. Patient denied pain to inguinal area, testicular pain, penile discharge, dysuria, abdominal pain, fever, weight loss, or fatigue. The patient denied history of inguinal hernias or any recent heavy lifting or straining. The only other complaint at the time of visit was a rash to the right chin, right torso, right forearm, and genital area for several days. The patient was seen in an emergency room and the rash diagnosed as contact dermatitis that was due to a change in soap 2 days prior to the rash appearing.

Patient was preparing to enter his senior year of high school. He denied tobacco, alcohol, or drug use. The patient had been sexually active and had four lifetime partners, all females. Patient stated he did use condoms with all sexual intercourse. He did have multiple tattoos and denied any international travel.

On exam, this patient was noted to have a hypopigmented, raised flat rash to the right lower face and chin, right forearm, right torso, penis, and scrotum (see Figure 1). Lesions were also found on palms and soles. The rash was non-tender and no erythema was noted. The patient also had cervical lymphadenopathy to the left lateral neck with mild tenderness and bilateral palpable axillary nodes that were non-tender. The most significant finding was bilateral 3 cm × 2.5 cm inguinal nodes that were non-tender.



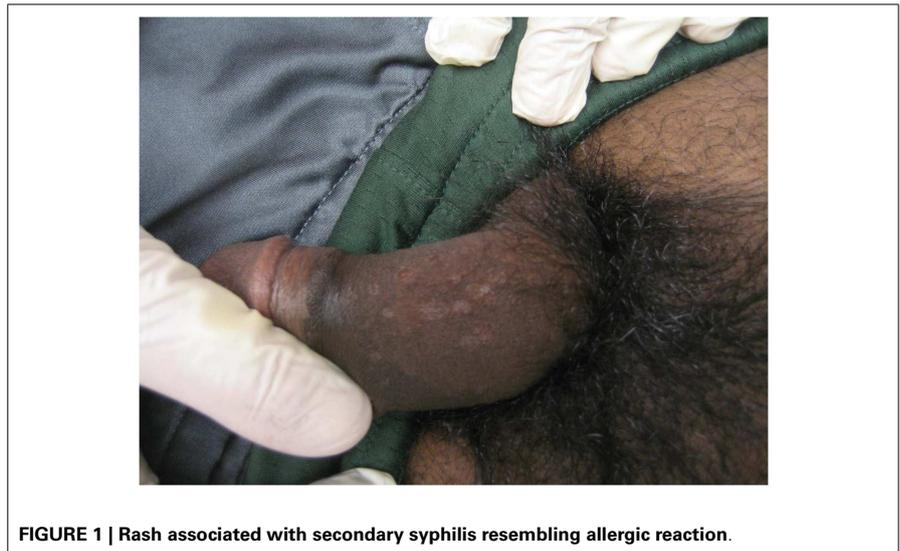

FIGURE 1 | Rash associated with secondary syphilis resembling allergic reaction.

After extensive testing was performed to rule out infectious process, the patient had a positive rapid plasma regain (RPR) and a positive follow-up *Treponema pallidum* particle agglutination assay (TP-PA), which confirmed the diagnosis of secondary syphilis and appropriate treatment was administered. The patient denied noticing an initial chancre associated with primary syphilis.

DISCUSSION

Due to the presentation of this patient, it would be very easy to misdiagnose the symptoms as viral illness and/or dermatitis. The lowest documented rates of syphilis were in the year 2000, but have been slowly increasing over the past decade (1). It is important to consider this diagnosis in all individuals with any known high-risk behaviors and screen at any appropriate opportunity (1–5). It is impossible to verify if this patient contracted the infection from sexual activity or the tattooing process. Remembering to consider syphilis in sexually active adolescents presenting with unusual rash is key to early diagnosis.

REFERENCES

1. Sexually Transmitted Disease Surveillance. Centers for Disease Control (2011). Available from: <http://www.cdc.gov/std/stats11/syphilis.htm>
2. Workowski KA, Berman S; Centers for Disease Control and Prevention (CDC). Sexually transmitted diseases treatment guidelines, 2010. *MMWR Recomm Rep* (2010) 59(RR-12):1–110.
3. Sexually Transmitted Diseases Treatment Guidelines. (2010). Available from: <http://www.cdc.gov/std/treatment/2010/>
4. Syphilis, CDC Fact Sheet. (2013). Available from: <http://www.cdc.gov/std/syphilis/STDFact-Syphilis.htm>
5. Syphilis. (2013). Available from: <http://www.cdc.gov/std/syphilis/default.htm>

Received: 10 February 2014; accepted: 10 February 2014; published online: 06 March 2014.

Citation: Burnett A and Omar HA (2014) Syphilis: a forgotten sexually transmitted disease? *Front. Public Health* 2:15. doi: 10.3389/fpubh.2014.00015

This article was submitted to Child Health and Human Development, a section of the journal *Frontiers in Public Health*.

Copyright © 2014 Burnett and Omar. This is an open-access article distributed under the terms of the Creative Commons Attribution License (CC BY). The use, distribution or reproduction in other forums is permitted, provided the original author(s) or licensor are credited and that the original publication in this journal is cited, in accordance with accepted academic practice. No use, distribution or reproduction is permitted which does not comply with these terms.